Dr Andrew Watts BVSc Equine Veterinarian 422 Grandview Rd. Pullenvale Qld 4069 Australia: 0406 060 960



VETERINARY REPORT

HORSE: HERO DESCRIPTION: 16YO BAY PONY GLDG DATE OF EXAMINATION: 31ST AUG 23 / 10TH DEC 23 PLACE: EQUINE PODIATRY FACILITY PULLENVALE

Clinical Examination:



HERO 31ST AUG 23

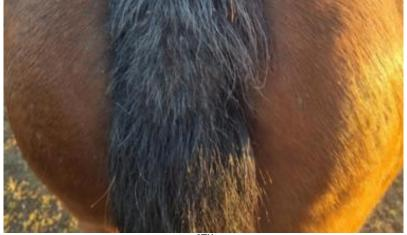

HERO 1^{0TH} DEC 23

Clinical examination on 31st Aug showed skin irritation of the base of the tail, mane and poll. The base of the tail and mid neck dorsal crest shows focal discharging sites of infection.

Re examination on 1st Dec 23 shows resolution of topical infection and hair regrowth over mane, face and tail base as seen in photographs.

History:

The gelding has been treated previously with various unknown corticosteroids that had proved nonresponsive.

Recommendations:

Continue TOTAL GOLD supplementation and daily rugging.

Please do not hesitate to contact me if you have any further queries,

Yours Sincerely,

Dr Andrew Watts B.V.Sc.